

Označi strukture na slikah!

Dihala, sečila, spolovila

concha nasalis
media

meatus nasi medius

vestibulum nasi

maxila

concha nasalis
inferior



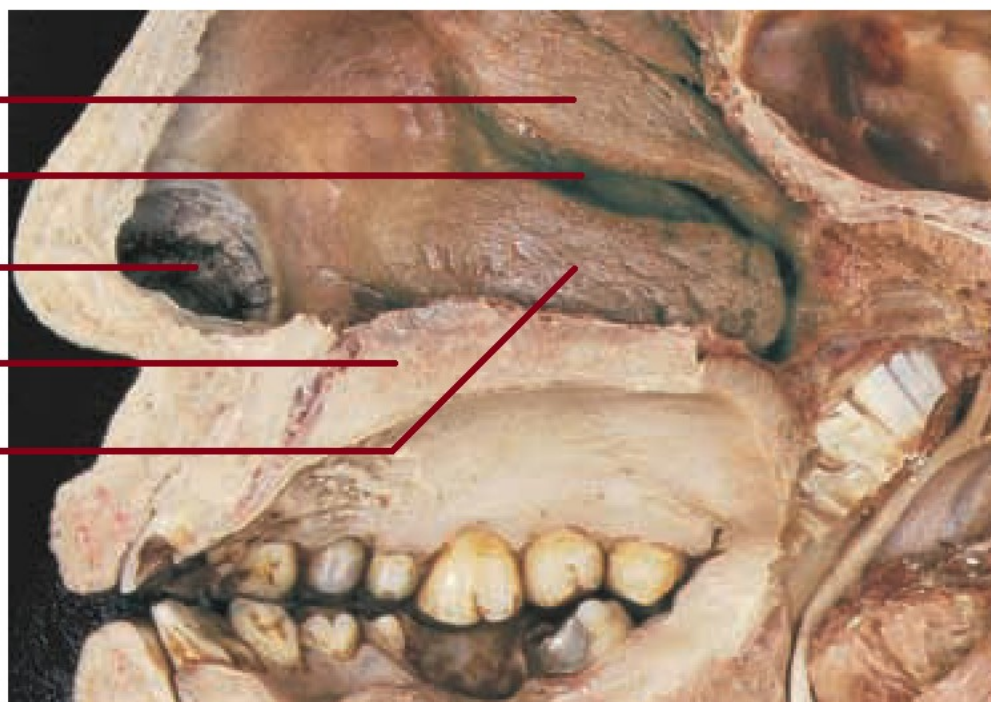

epiglottis

cartilago thyroidea

n. laryngeus
superior

cartilago thyroidea

m.
cricothyroideus

trachea





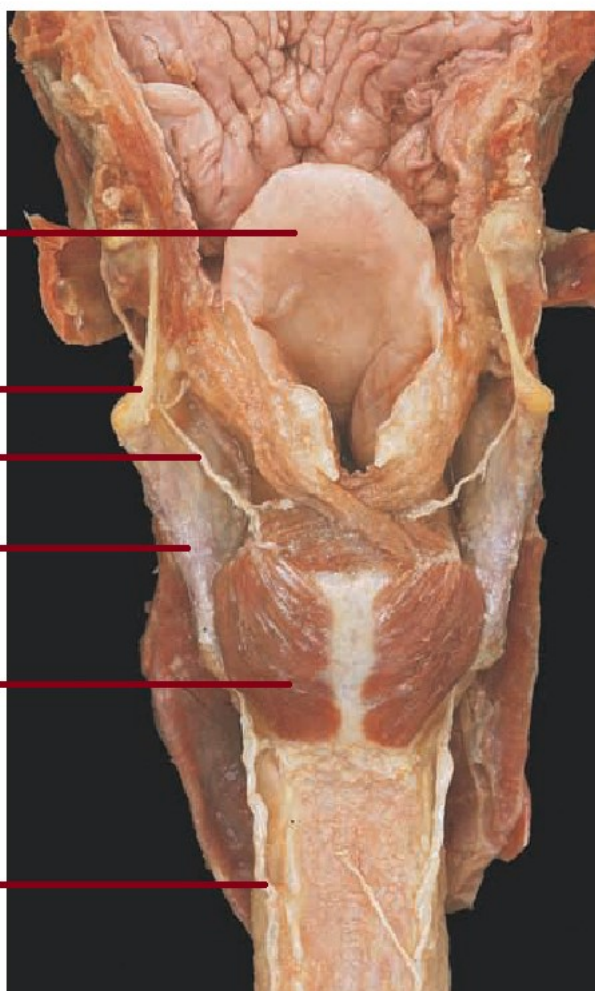

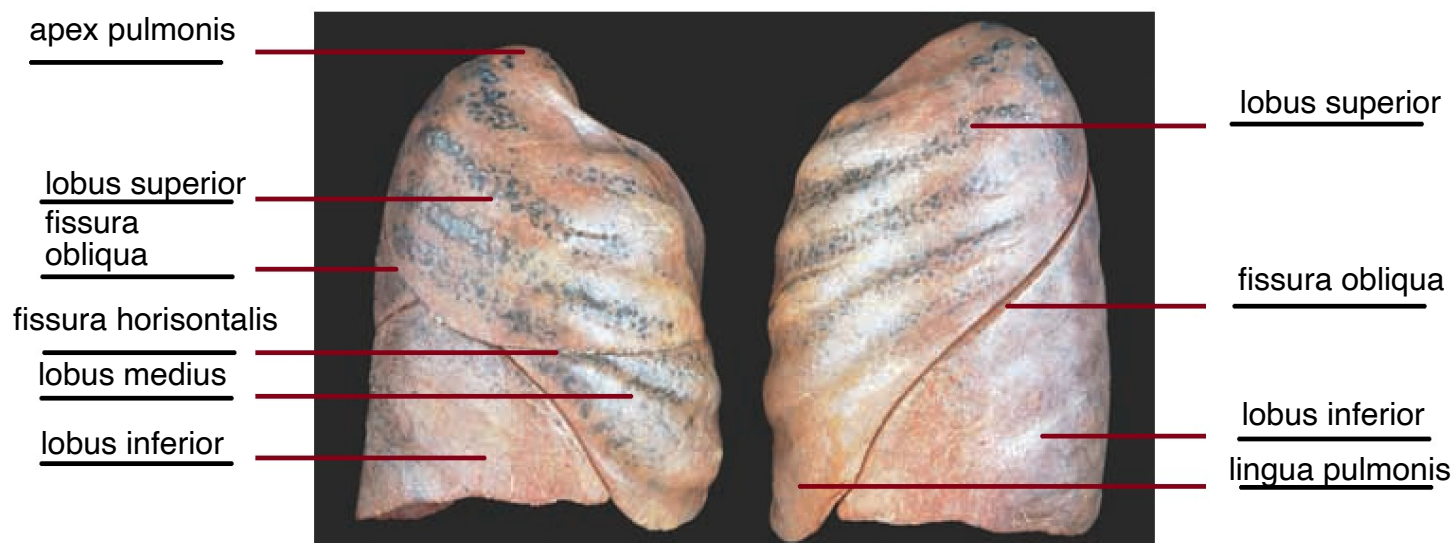

Levo na sliki je desno pljučno krilo, desno pa levo pljučno krilo.



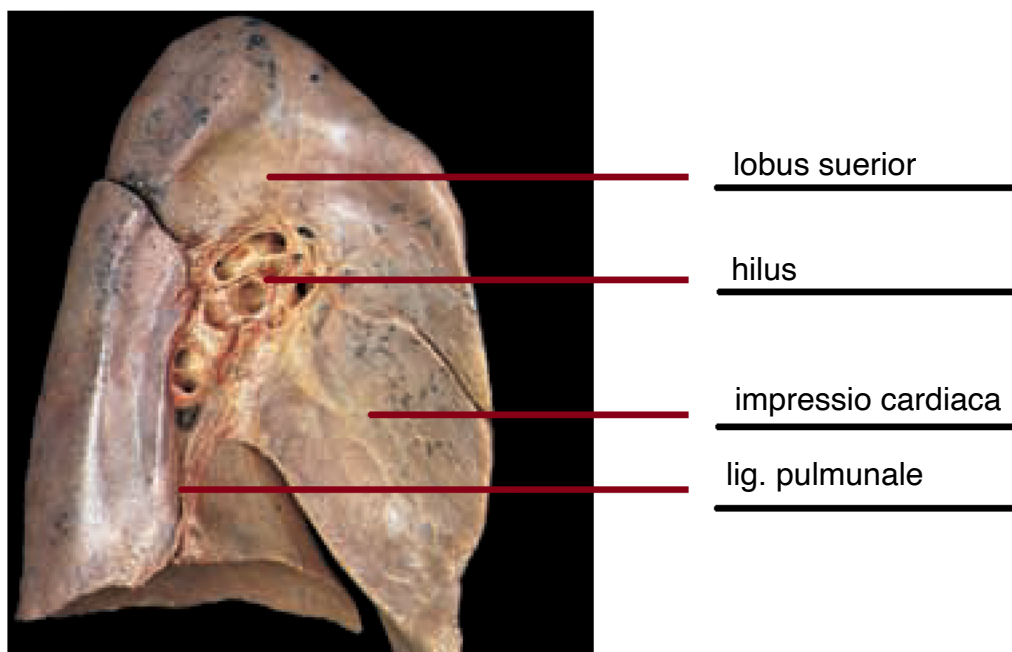

glandula
thyroidea

v.
brachiocephalic
a

trachea

arteria
pulmonalis

bronhus
principalis dexter

vena cava
inferior

desno pljučno krilo

diafragma

a. subclavia

arcus aortae

levo pljučno krilo

esophagus

aorta abdominis

n. phrenicus

lobus inferior



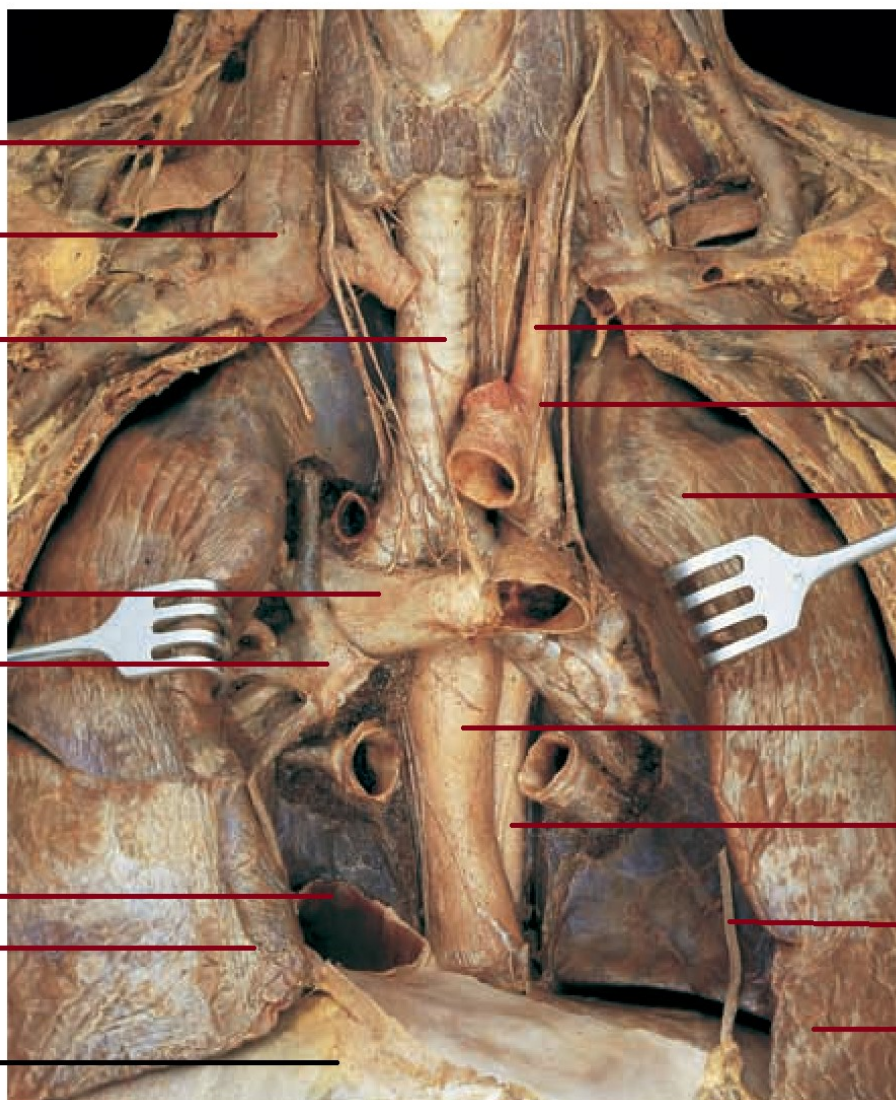

aorta
abdominalis

vena cava inferior

ren dextra

glandula
suprarenalis

ren sinistra

arteria renalis
sinistra

vena renalis
sinistra

urethra sinister







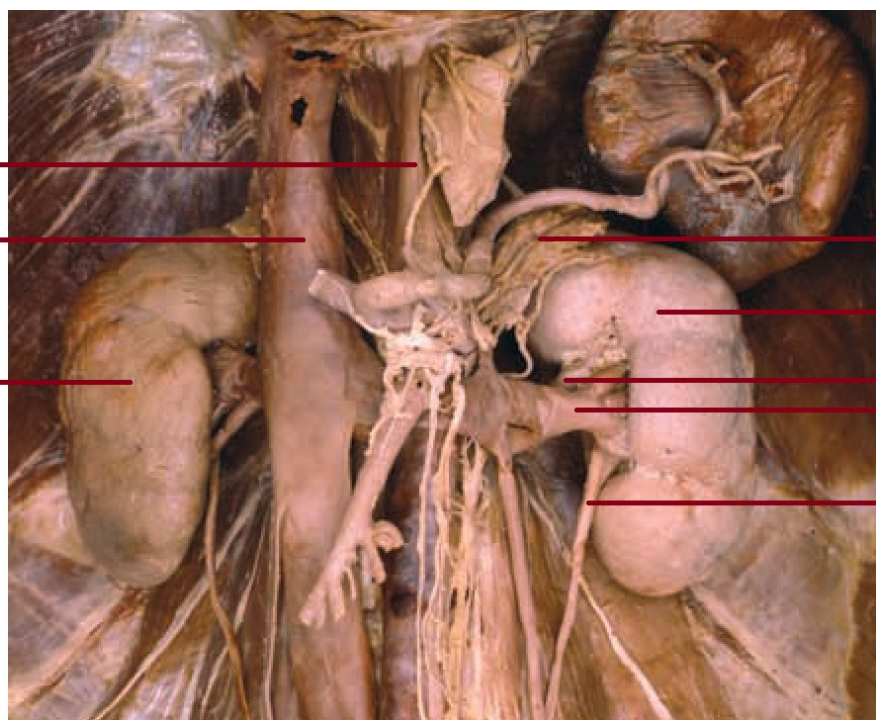

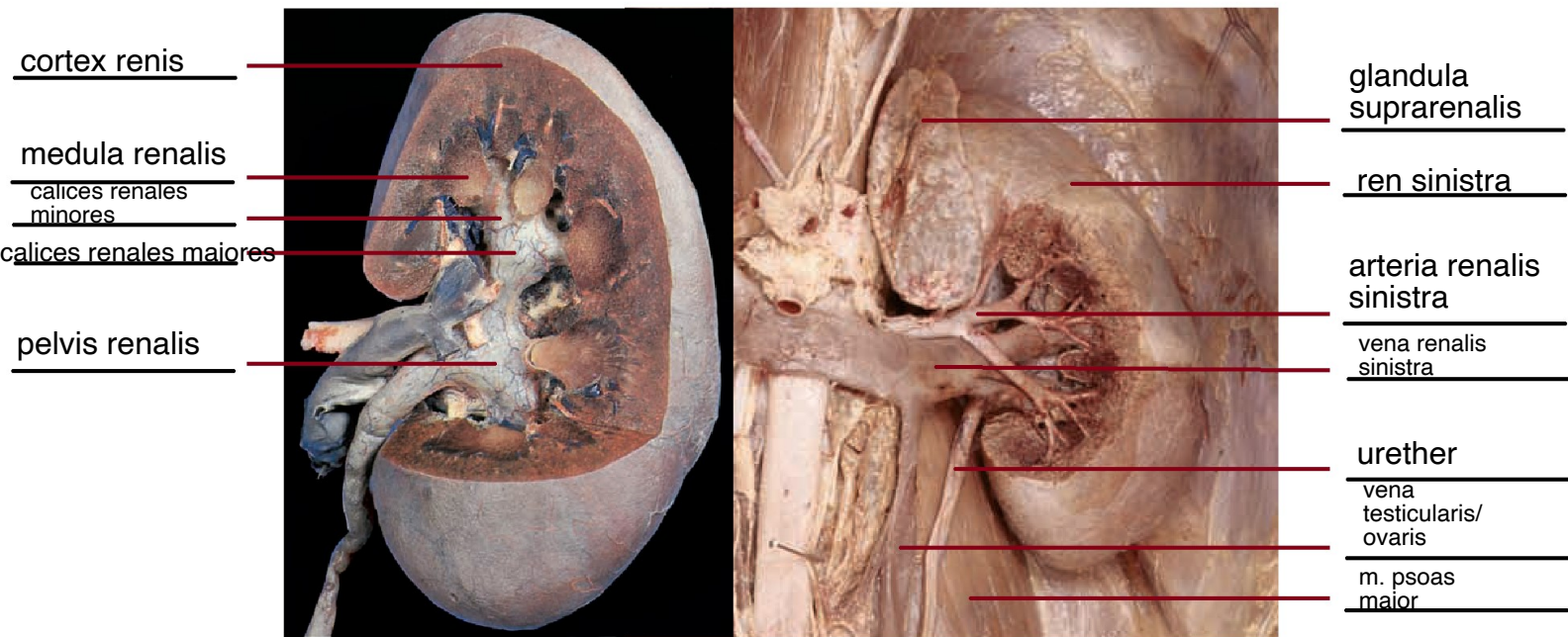

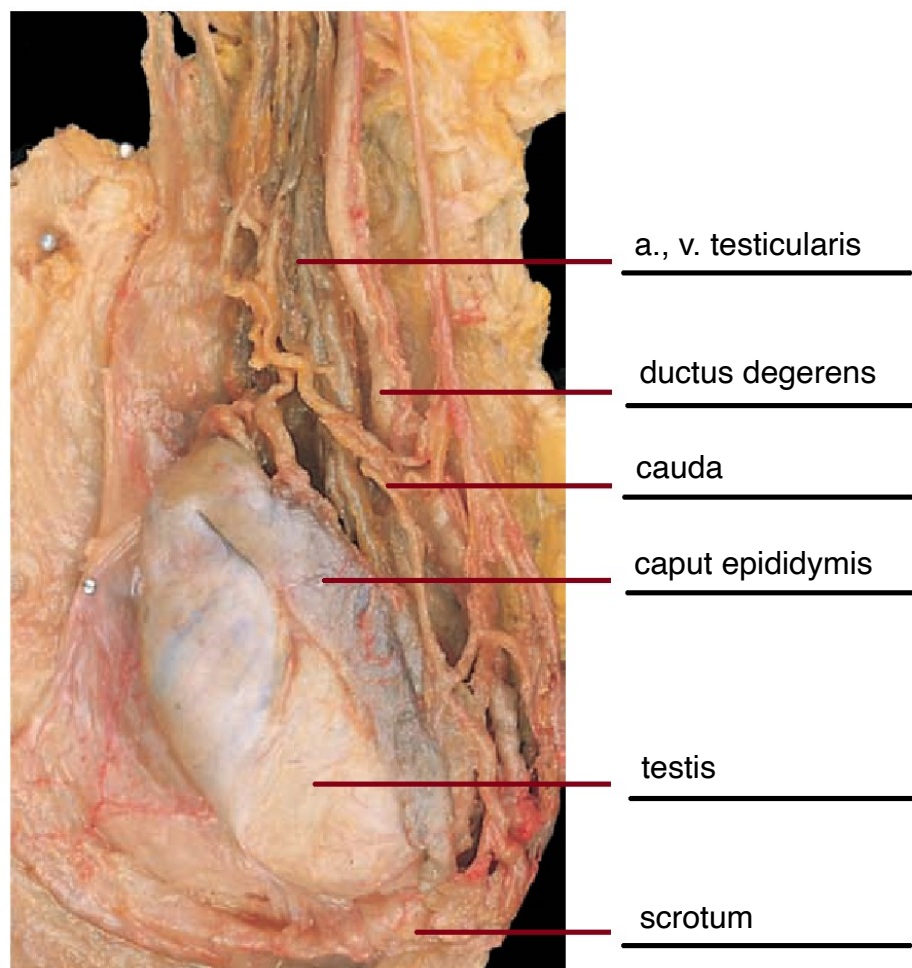

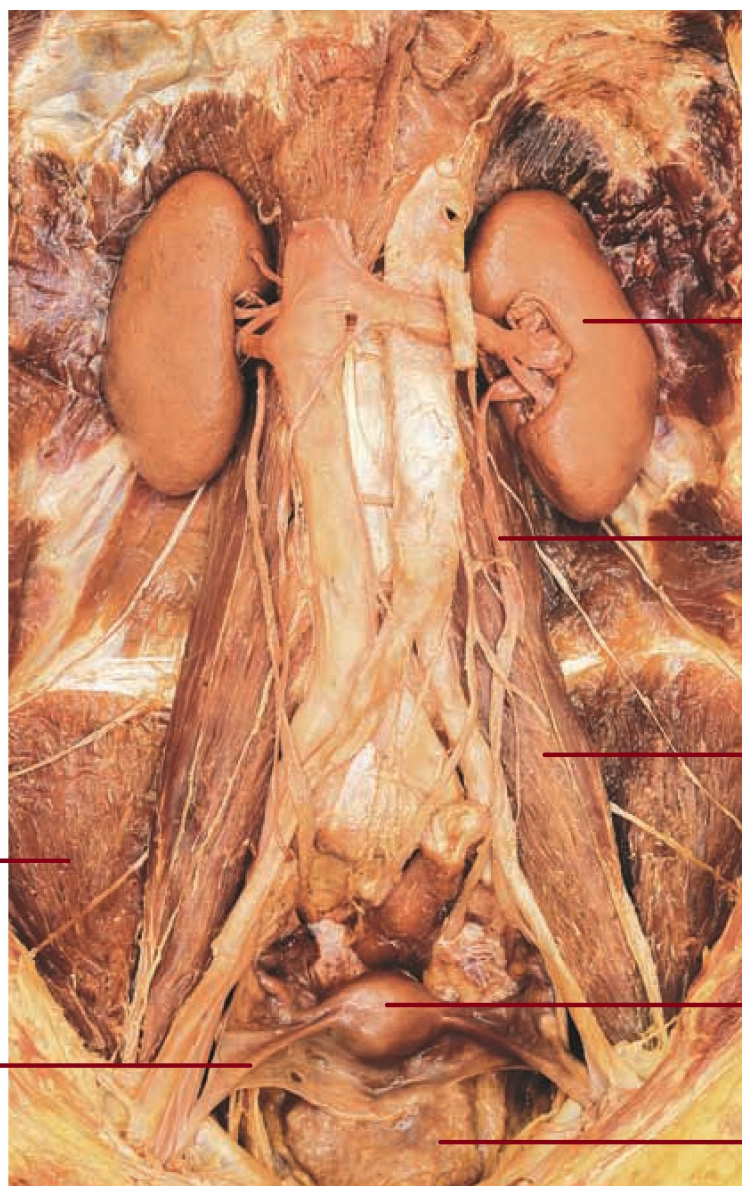

m. iliacus

lig. teres uteri

ren sinistra

urether

m. psoas major

uterus

vescia urinaria



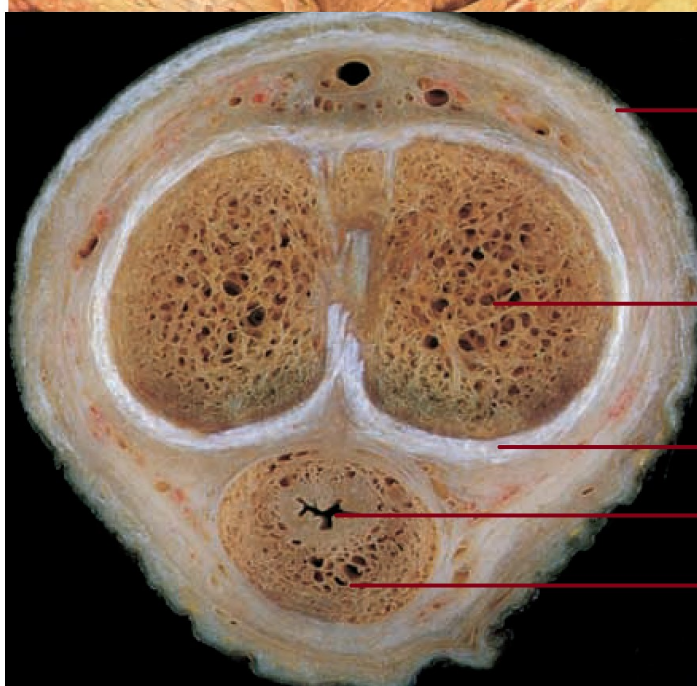

integumentum commune

corpus cavernosum

tunica albuginea

urethra masculina

corpus spongiosus



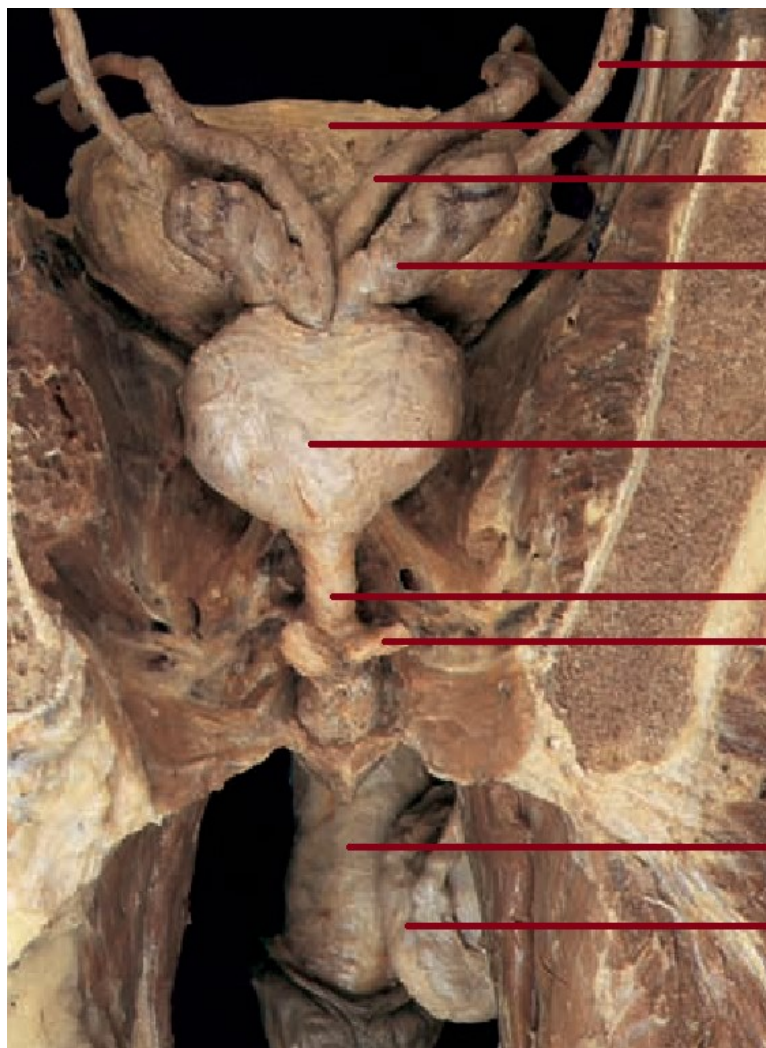

urether

vesica urinaria

ampula ductus deferens

glandula vesiculosa

prostata

urethra vena testicularis

glandula bulbourethralis

penis

testis



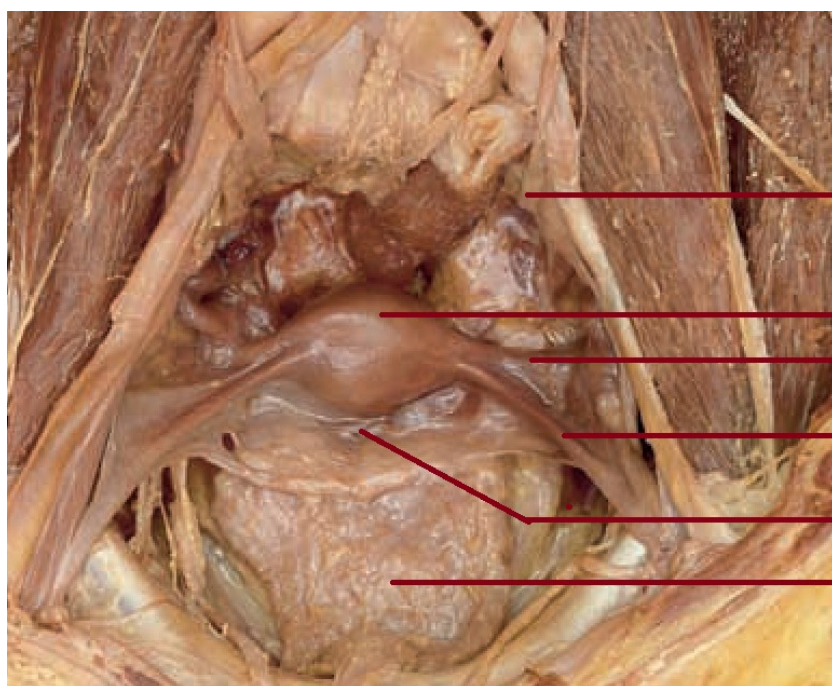

urether

fundus uteril

tuba uterina

ligamentum teres uteri

excavatio vesicouterina

vesica urinaria

uterus, fundus

spatium retropubicum

ostium uteri

symphysis pubica

vagina



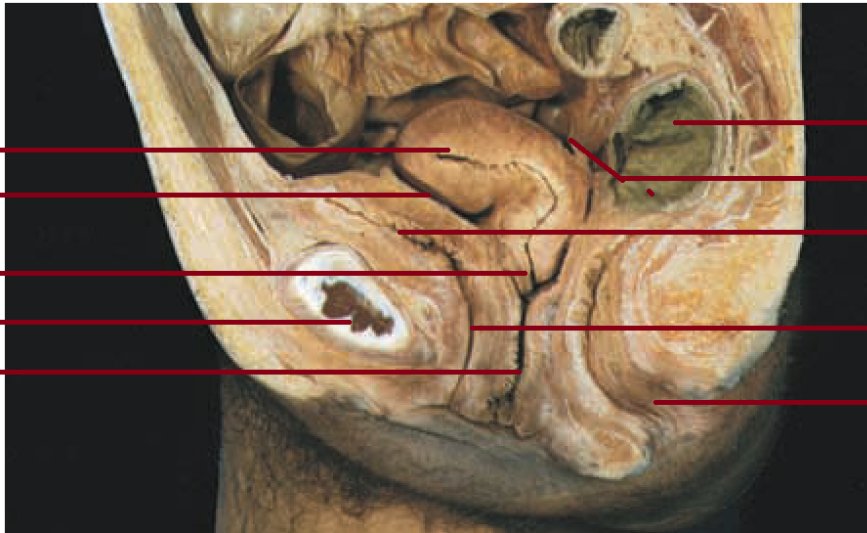

rectum

cavum douglasi

vesica urinaria

urethra feminina

anus